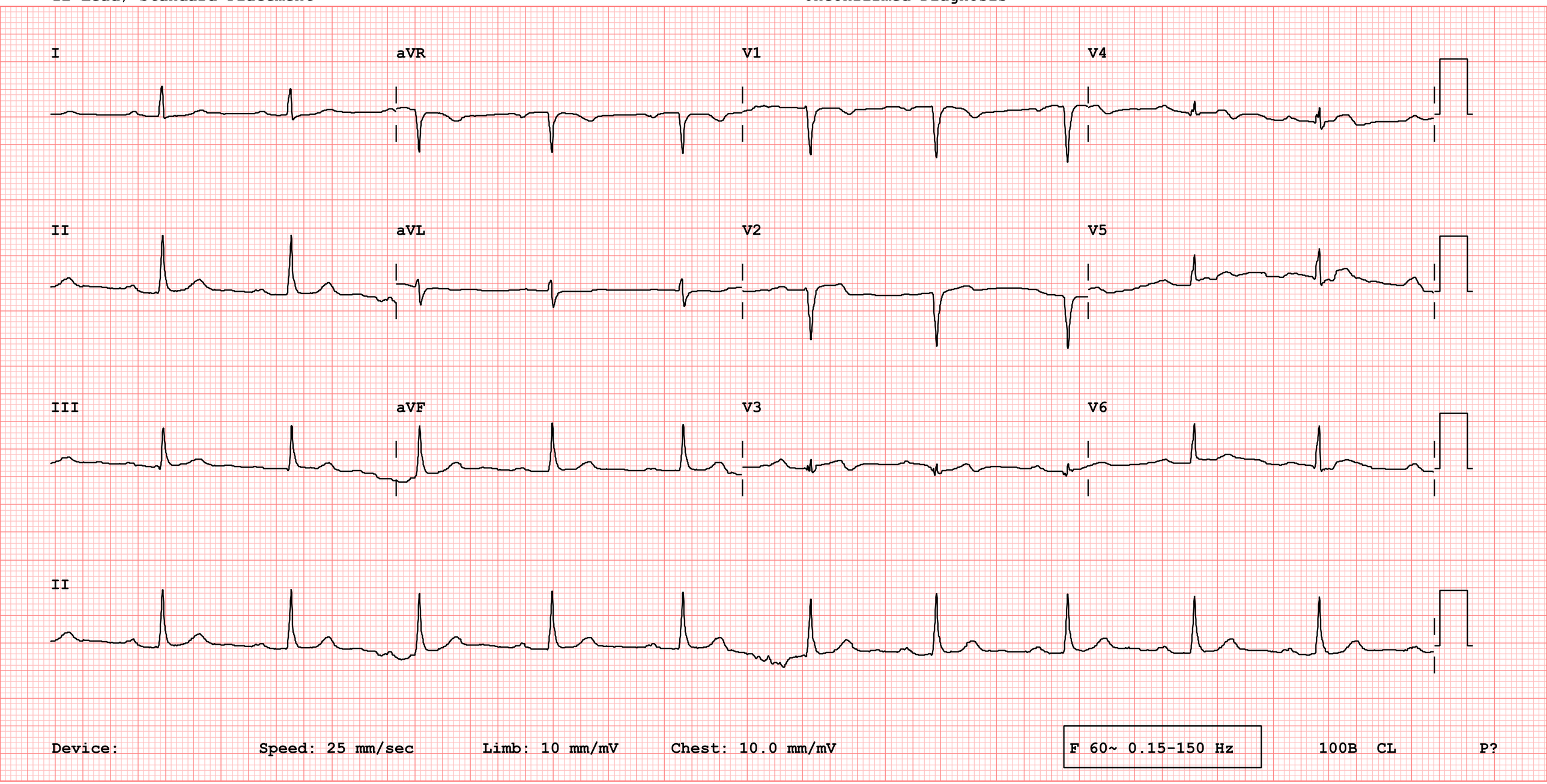
PONUGANTI SATYANARAYANA 03/07/2022 10:13:43

74 Years Male SRINIVASA HEART CENTRE,HNK,WGL.

Rate	65	. SINUS RHYTHM	normal P axis, V-rate 50- 99
RR	923	. PROLONGED PR INTERVAL	PR >220, V-rate 50- 90
PR	233	. LOW VOLTAGE, PRECORDIAL LEADS	precordial leads <1.0mV
QRSD	94	. ANTEROSEPTAL INFARCT, OLD	Q >40mS, V1-V2
QT	381		
QTcB	397		
QTcF	391		
--AXIS--			
P	15		
QRS	69		
T	64		

- ABNORMAL ECG -

12 Lead; Standard Placement Unconfirmed Diagnosis



Device: Speed: 25 mm/sec Limb: 10 mm/mV Chest: 10.0 mm/mV F 60~ 0.15-150 Hz 100B CL P?